### **Research and report**

# Discussion on visualization techniques for diabetic retinopathy screening

Xuelong Jin\*

1.Department of Physiology and Pathophysiology, Tianjin Medical University Qixiangtai Road, Heping district, Tianjin300070, China.
\*Correspondingauthor: Professor Xuelong Jin, E-mail:jinxl2003@163.com Received: June1,2023; Accepted: June30, 2022

#### Background

In theory, fundus examination with traditional ophthalmoscopy should be able to detect fundus microvascular arteriosclerosis. fundus hemorrhage, fundus vascular infarction, neuropathy, papilledema[1,7,8]. In fact, the technical proficiency of fundus examiners affects whether they can see the retina clearly. When the subject's pupil, ophthalmoscope, and examiner's pupil are in line, the examiner should be able to see a certain area of the retina, and maintaining line only for a moment. Even if the examiner sees the area of the retina that he wants to see. the maintenance of this instantaneous memory and the ability of fundus image analysis on instantaneous based the memory are limited.

Professional title: Professor

#### Objective

To explore the accurate method of microvascular visual detection, and to provide clinical reference for the early detection of diabetes complicated with vascular disease. Method

VPT-I (Bio-Thesiometer) was used to non-invasively detect the sensory sensitivity of the nervous system to vibration in subjects with normal fasting blood glucose and above the upper limit of the normal range, and early detection of sensory dysfunction [1,4].

In addition, the Finnish Optomed Smartscope camera Without dilating the pupils camera was used to noninvasively record binocular fundus images, analyze the images of fundus blood vessels, and understand whether the subjects with hyperglycemia had vascular lesions.

#### Result

A small amount of retinal microangiopathy was found in the examined patients, which provided

Correspondence author: Xuelong Jin, Ph.D. degree

Research direction: Cerebral vascular diseases; Brain science;Nerve regeneration; Microcirculation; Physiology. Department of Physiology and Pathophysiology, Tianjin Medical University, China.

an objective visual reference for the further diagnosis of diabetic microangiopathy.

We were able to capture images of key areas of the retina and analyze them further to reveal the nature of the abnormality, making the diagnosis more accurate[2].

# Discussion

We retain the fasting blood glucose value, glycosylated hemoglobin value and glucose tolerance test results of the date of capturing the fundus image, so the fundus image analysis is more valuable. The use of the Finnish Optomed Smartscope camera allows the retinal examination process to avoid pupil dilation, which saves time and eliminates the use of mydilation drugs.

Using paired analysis of retinal microvascular imaging and blood glucose values, we identified severe diabetes in potential patients and provided an important medical avenue to avoid diabetic retinopathy blindness[3].

The use of non-invasive fundus photography for patients with glaucoma and other conditions that are not suitable for pupil dilation makes it possible to perform fundus retinal examination.

As one of the Windows of human microcirculation examination, fundus examination can help us early detect human microcirculation obstacles[2,3,4,5], such as microvascular infarction, microvascular bleeding, microthrombus and other problems[2,9,10], which is of great significance. The status of fundus blood vessels and the indication of microcirculation can also help us to understand the potential risk of stroke[6].

Furthermore, the retinal camera did not dilate the pupil to display information on the boundary of the optic disc [7], and in some stroke patients, blurring of the boundary of the optic disc may result from intracranial hypertension [1,6,9]. Conclusions hand-held fundus camera replace can diabetic ophthalmoscope for retinopathy microangiopathy and can detect diabetic retinopathy in time, it has important clinical reference value for the prevention of diabetes-induced cerebrovascular disease. Retinal examination without pupillary dilatation is fast and the image is clear and reliable [10] . Retinal microvascular screening improves the accuracy of diagnosis.

# Reference

1. Liu B, Hu Y, Ma G, et al. Reduced Retinal Microvascular Perfusion in Patients With Stroke Detected by Optical Coherence Tomography Angiography. Front Aging Neurosci. 2021 Apr 13;13:628336. doi: 10.3389/fnagi.2021.628336. eCollection 2021.PMID: 33927607

2. Wang J, Leng F, Li Z, et al. Retinal vascular abnormalities and associations with their cardiovascular and cerebrovascular Study diseases: а in rural southwestern Harbin, China. BMC Ophthalmol. 2020 Apr 6;20(1):136. doi: 10.1186/s12886-020-01407y.PMID: 32252694

3. Wang W, Lo ACY. Diabetic Retinopathy: Pathophysiology and Treatments. Int J Mol Sci. 2018 Jun 20;19(6):1816. doi: 10.3390/ijms19061816.PMID: 299 25789

4. Klyscz P, Ihl T, Laumeier I, et al. Retinal microvascular signs and recurrent vascular events in patients with TIA or minor stroke Stroke Vasc Neurol. 2023 Oct;8(5):379-386. doi: 10.1136/svn-2022-001784. Epub 2023 Mar 1. PMID: 36858463

5. Arnould L, Guenancia C, Binquet C, et al. Retinal vascular network: Changes with aging and systemic vascular disease (cardiac and cerebral) J Fr Ophtalmol. 2022 Jan;45(1):104-118. doi: 10.1016/j.jfo.2021.09.004. Epub 2021 Nov 23. PMID: 34836702

6. Gobron C, Erginay A, Massin P, et al. Microvascular retinal abnormalities in acute intracerebral haemorrhage and lacunar infarction Rev Neurol (Paris). 2014 Jan;170(1):13-8. doi: 10.1016/j.neurol.2013.07.029. Epub 2013 Nov 20. PMID: 24269117

7. Khaing TT, Aimmanee P, Makhanov S, et al. Vessel-based hybrid optic disk segmentation applied to mobile phone camera retinal images Med Biol Eng Comput. 2022 Feb;60(2):421-437. doi: 10.1007/s11517-021-02484-x. Epub 2022 Jan 6.PMID: 34988764

8. Fan Z, Rong Y, Cai X, et al. Optic Disk Detection in Fundus Image Based on Structured Learning. IEEE J Biomed Health Inform. 2018 Jan;22(1):224-234. doi: 10.1109/JBHI.2017.2723678. Epub 2017 Jul 5. PMID: 28692999

9. Dumitrascu OM, Demaerschalk BM, Valencia Sanchez C, et al. Retinal Microvascular Abnormalities Surrogate as Cerebrovascular Markers of Ischemic Disease: Meta-Α Analysis. J Stroke Cerebrovasc Dis. 2018

Jul;27(7):1960-1968.

doi:10.1016/j.jstrokecerebrovasdis. 2018.02.041. Epub 2018 Mar 20. PMID: 29571764

10. Kaze AD, Santhanam P, Erqou S, et al. Microvascular disease and cardiovascular outcomes among individuals with type 2 diabetes Diabetes Res Clin Pract. 2021 Jun;176:108859. doi: 10.1016/j.diabres.2021.108859. Epub 2021 May 12. PMID: 33989668Etc.

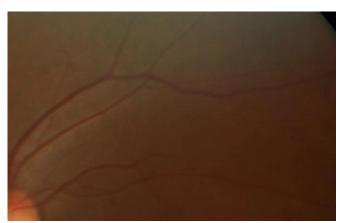

Fig1. As shown in Figure 1, a retinal camera without dilating the pupil can be used to obtain a clear image of the microvessels in different quadrants of the fundus retina.

# Nature medicine Japan



Fig2. As shown in Figure 2, clear images of the fundus and optic disc can be obtained using a retinal camera without pupil dilation.